

FIG. 1

FIG. 2

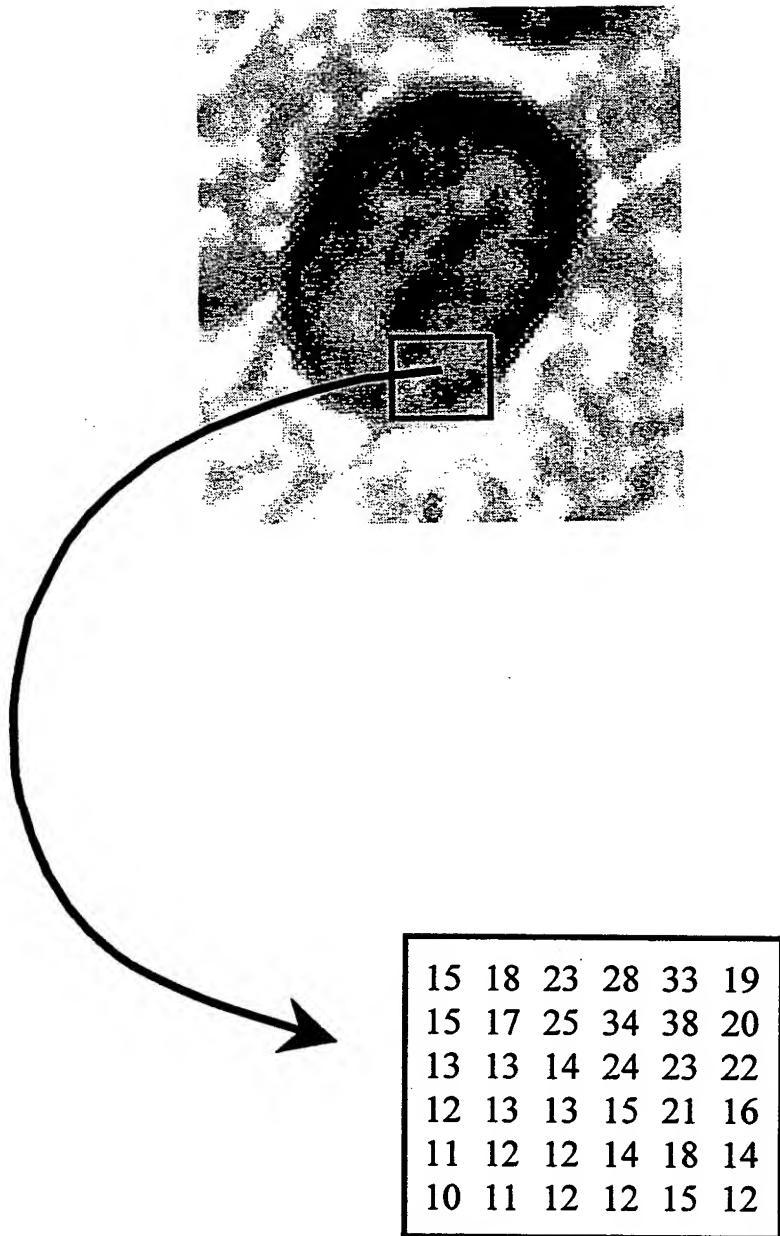

FIG. 3

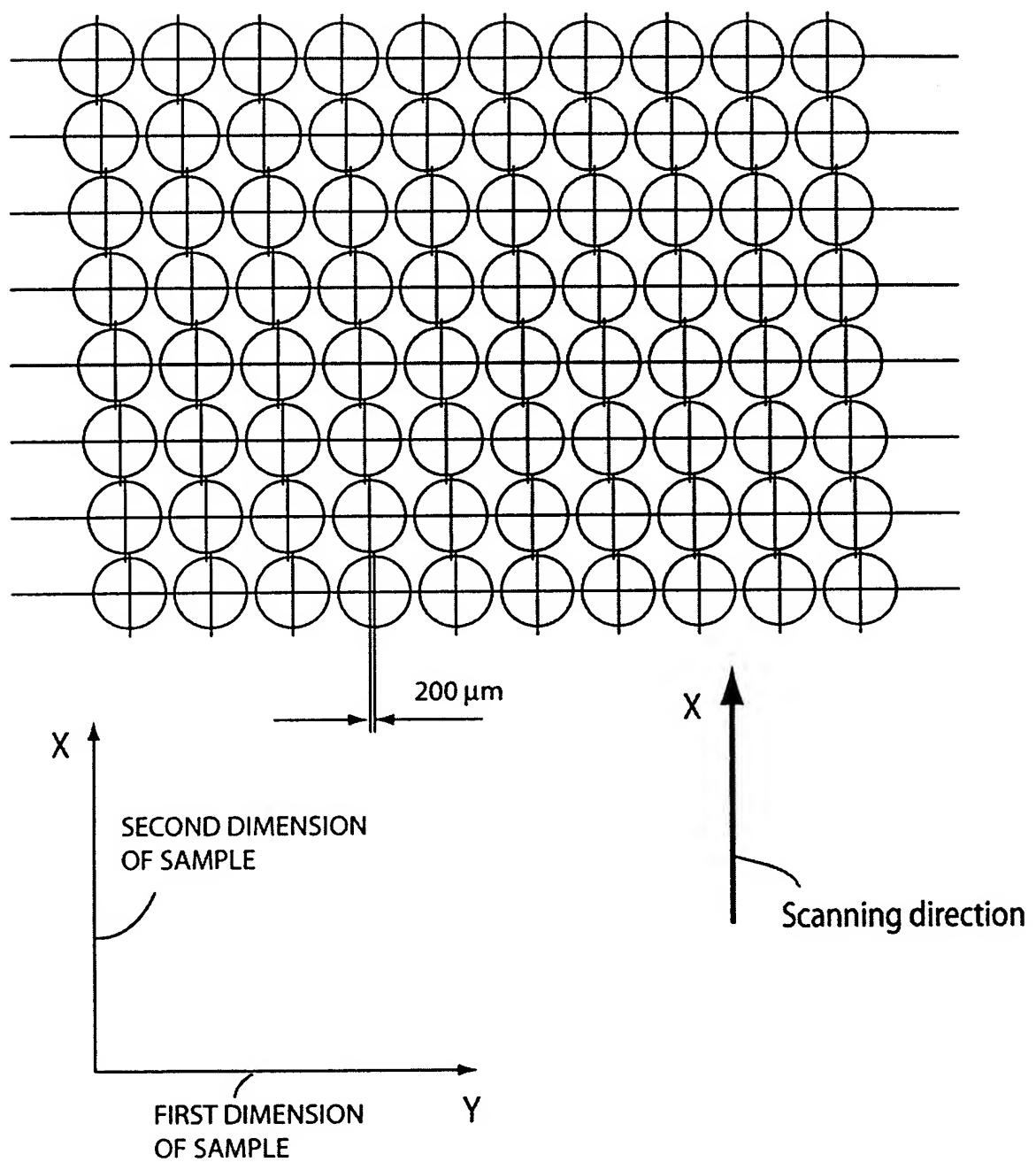

FIG. 4

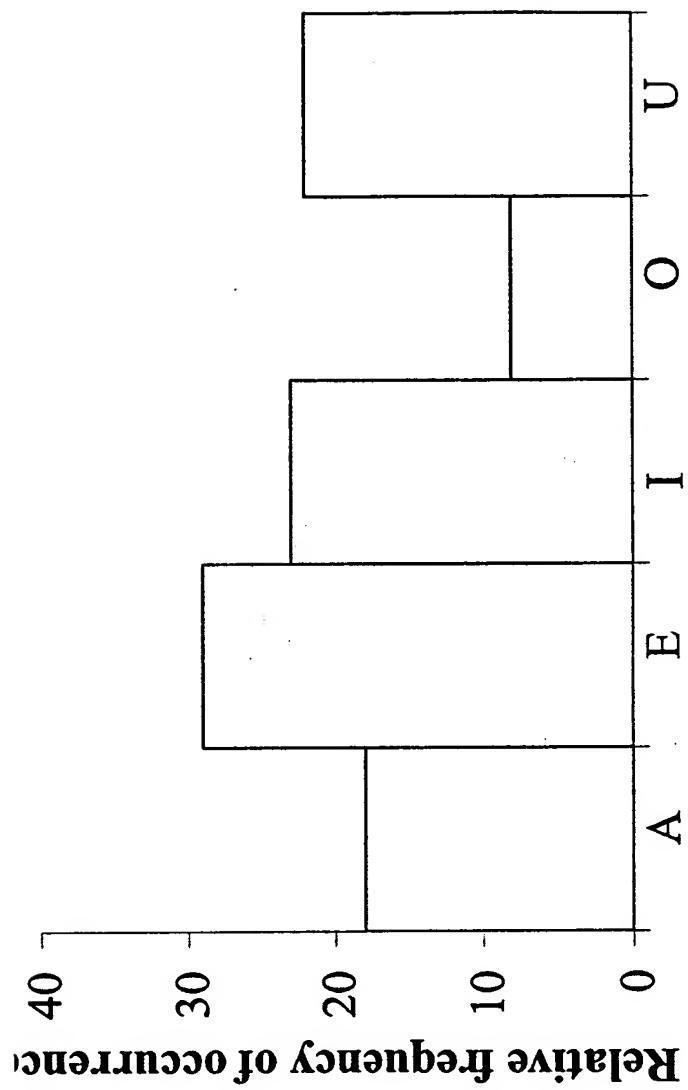

FIG. 5
PHB

FIG. 6



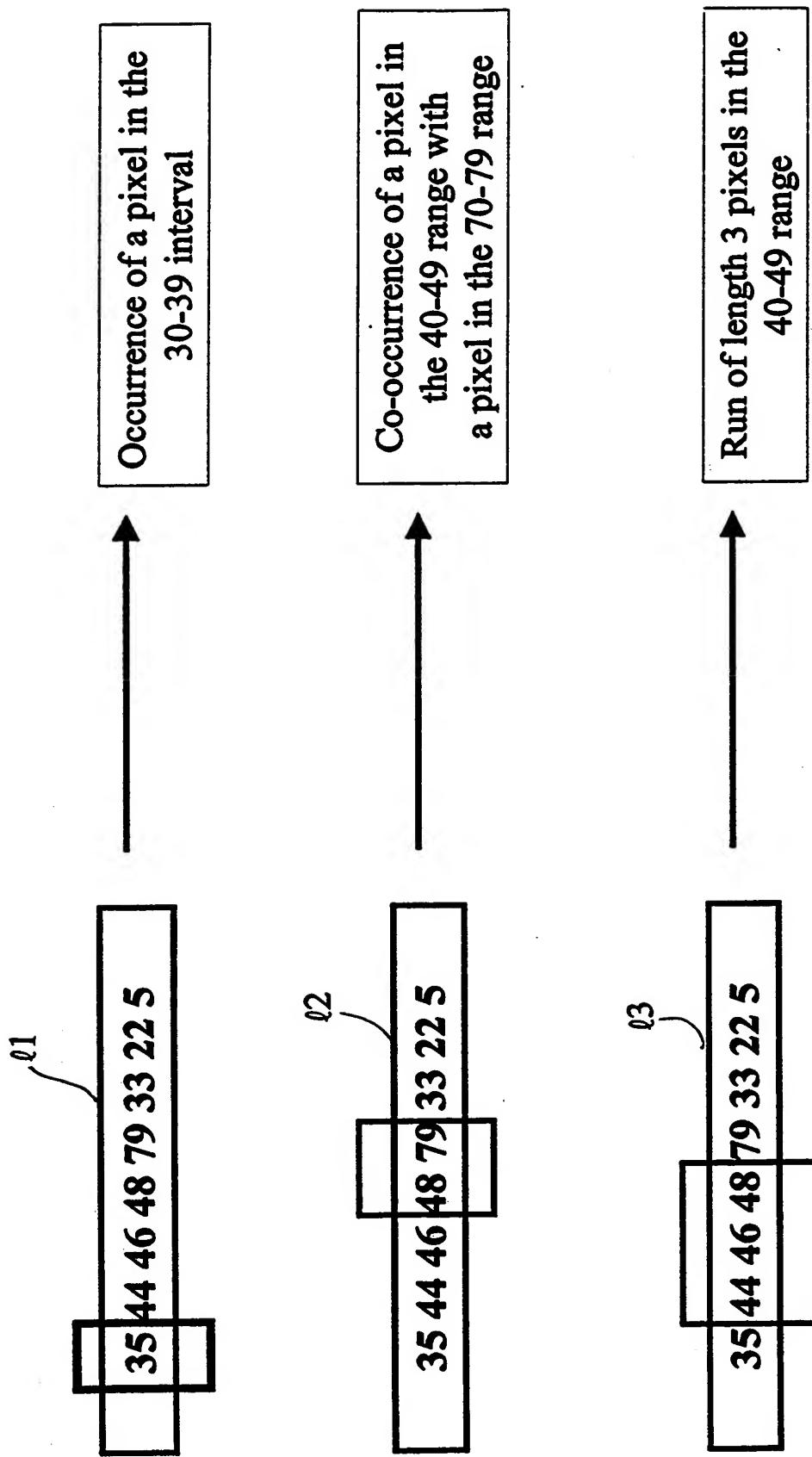

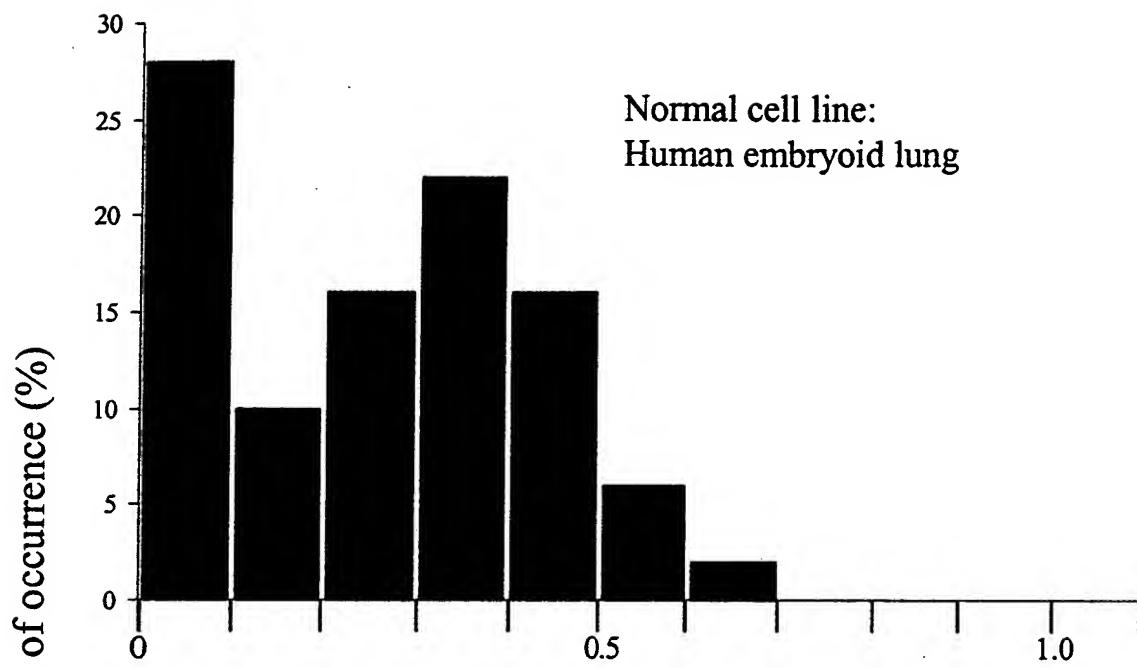

FIG. 7

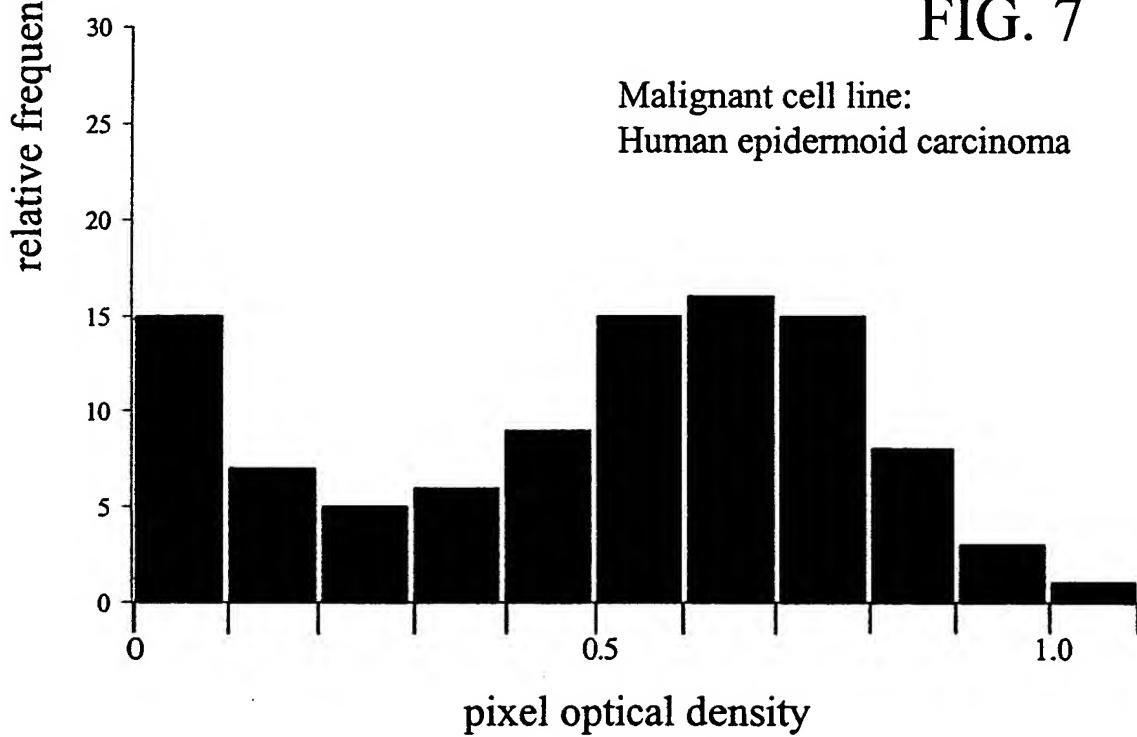

FIG. 8

FIG. 9



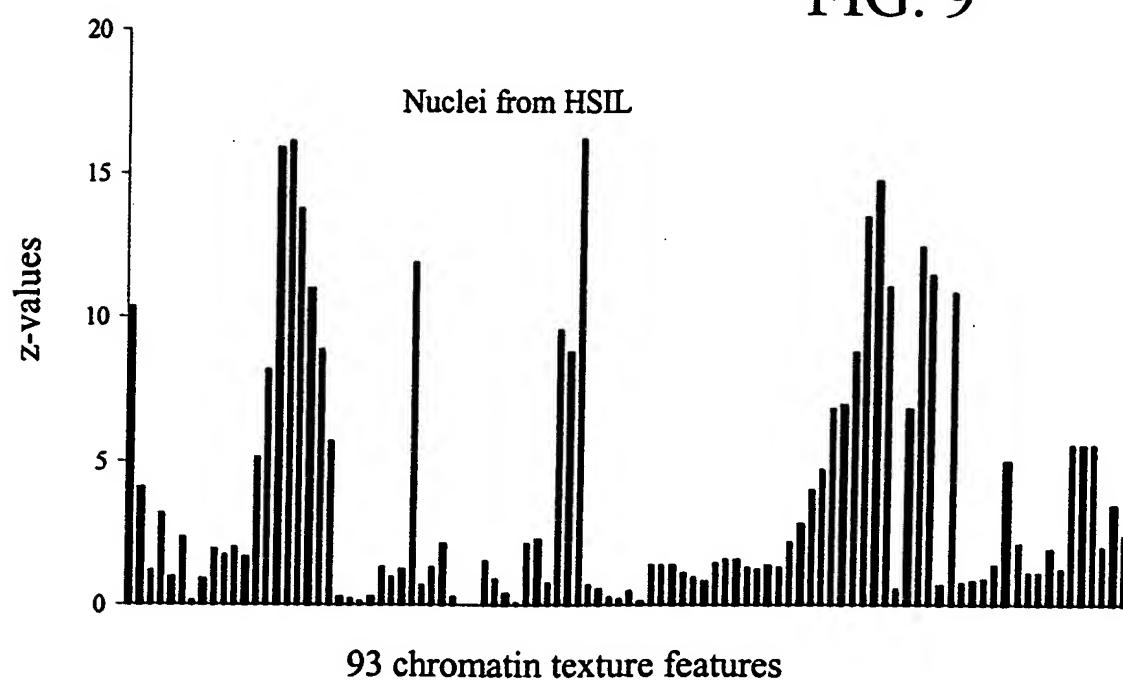

93 chromatin texture features

FIG. 10

FIG. 11

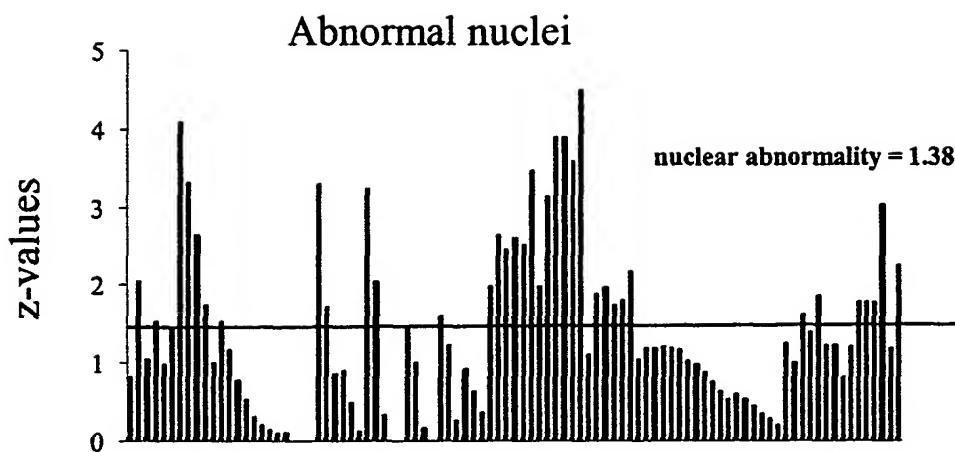

FIG. 12

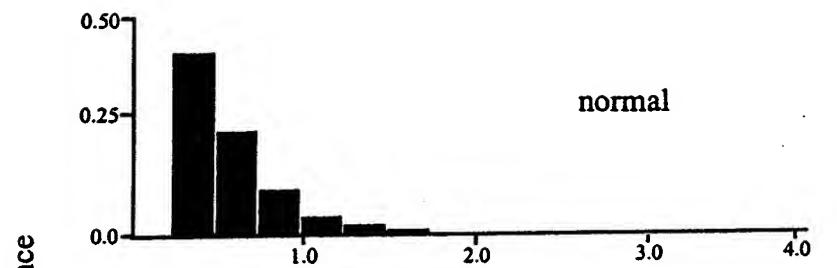

FIG. 13

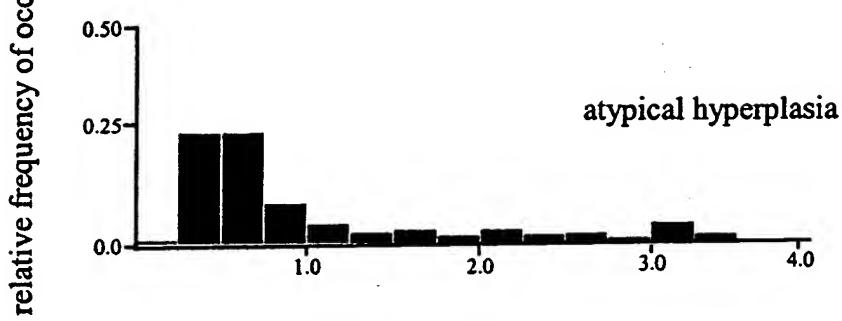

FIG. 14

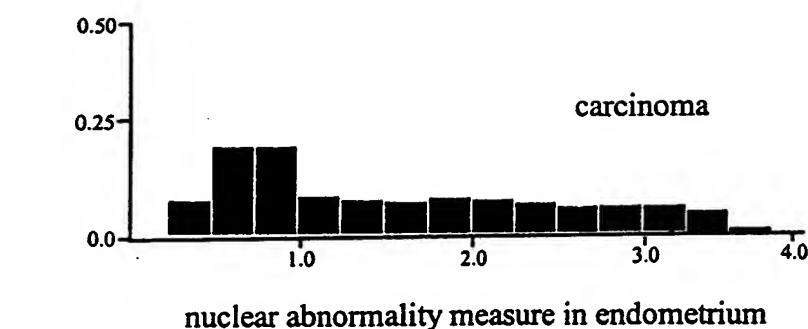

FIG. 15

nuclear abnormality measure in endometrium

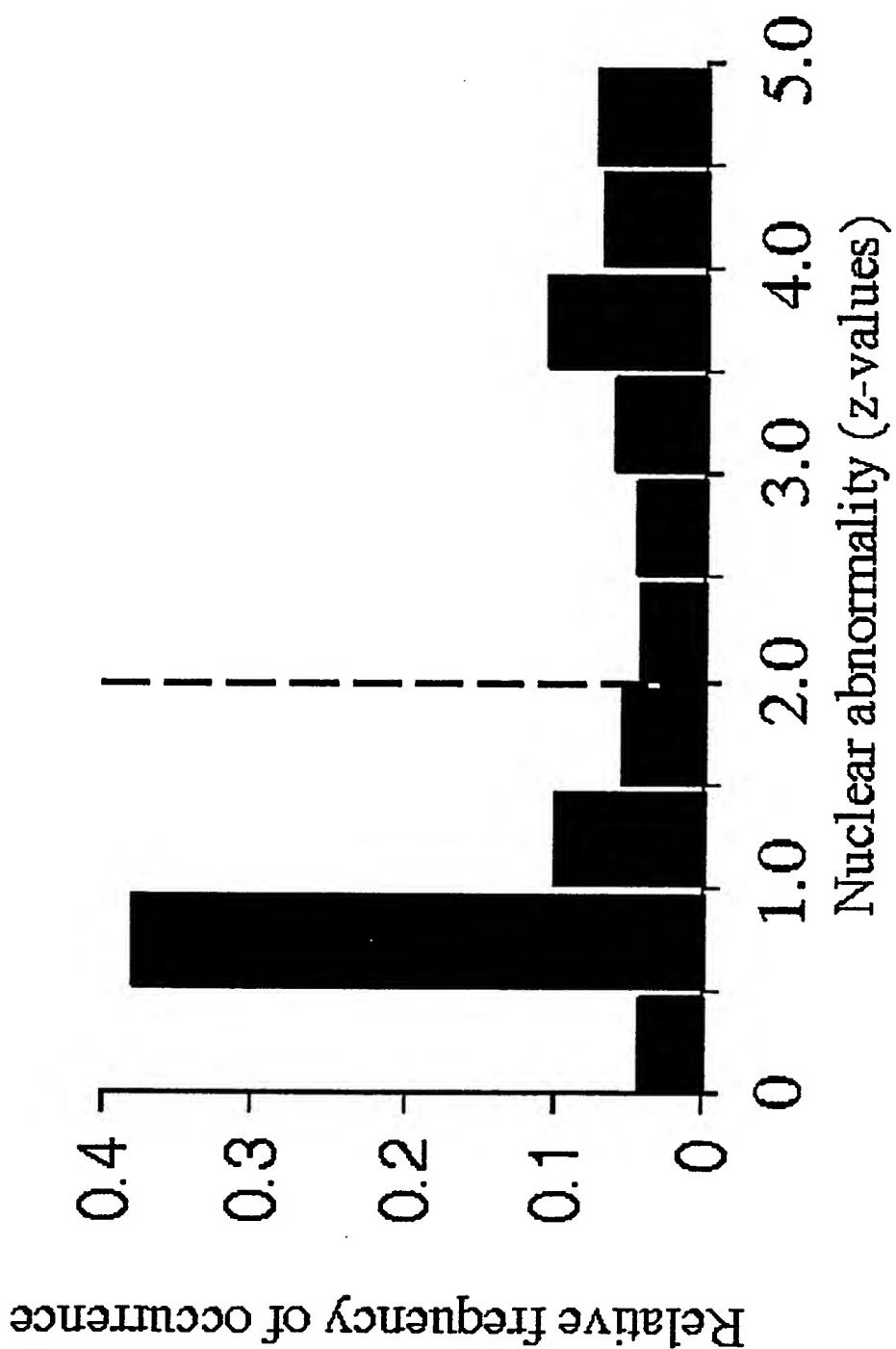

FIG. 16

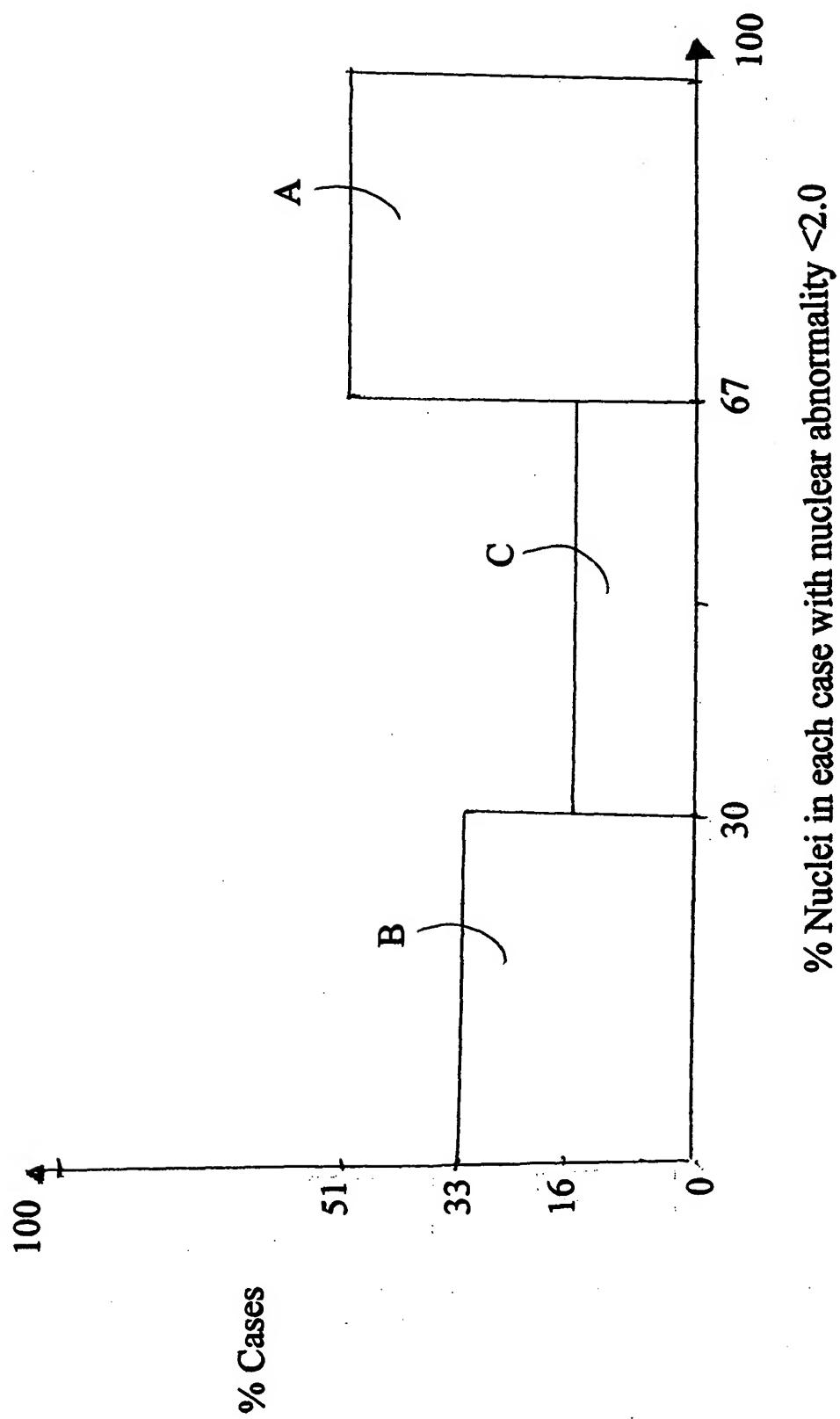

FIG. 17

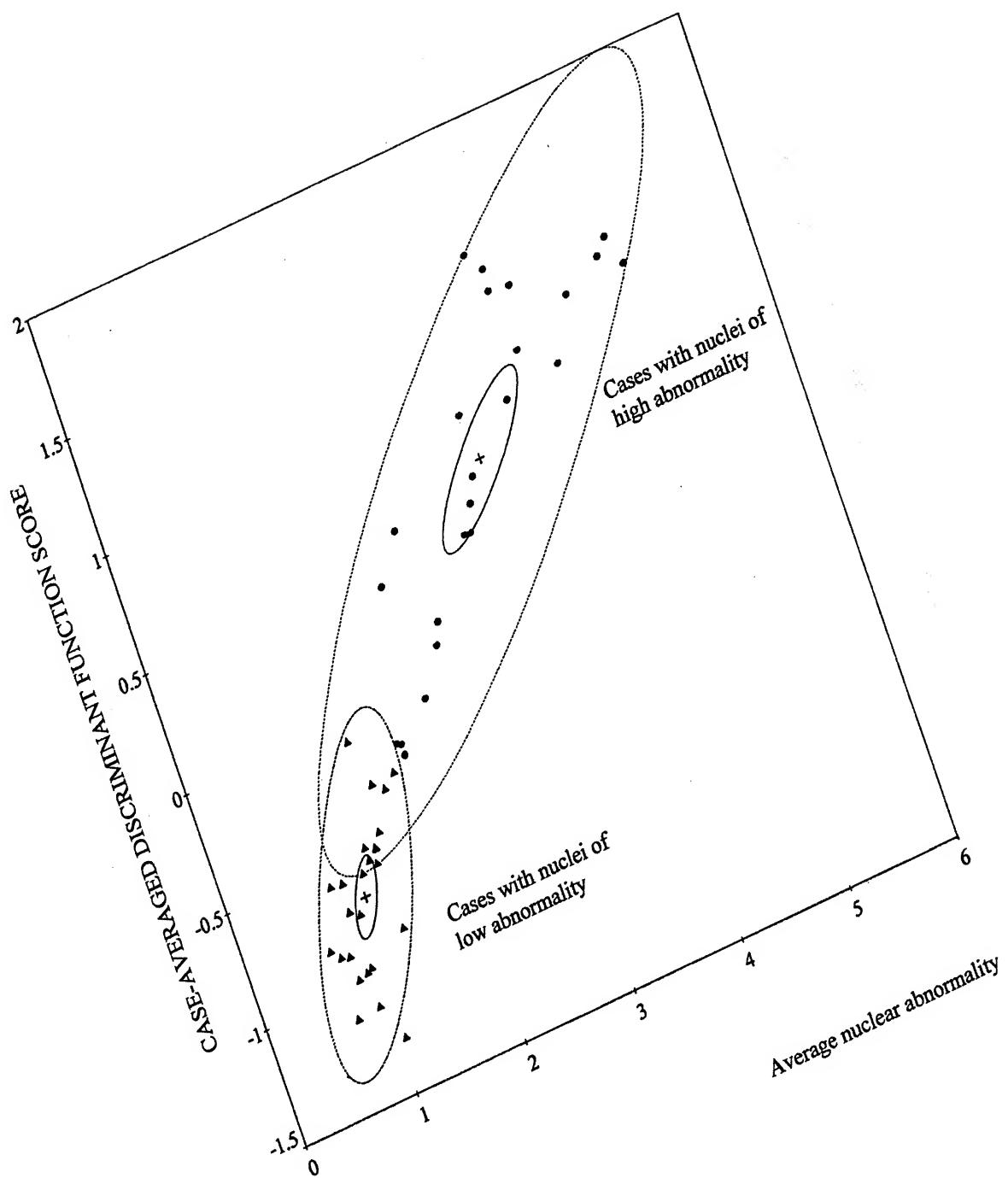

FIG. 18

NUCLEAR SIGNATURE
Cases with lower abnormality in rectal mucosa

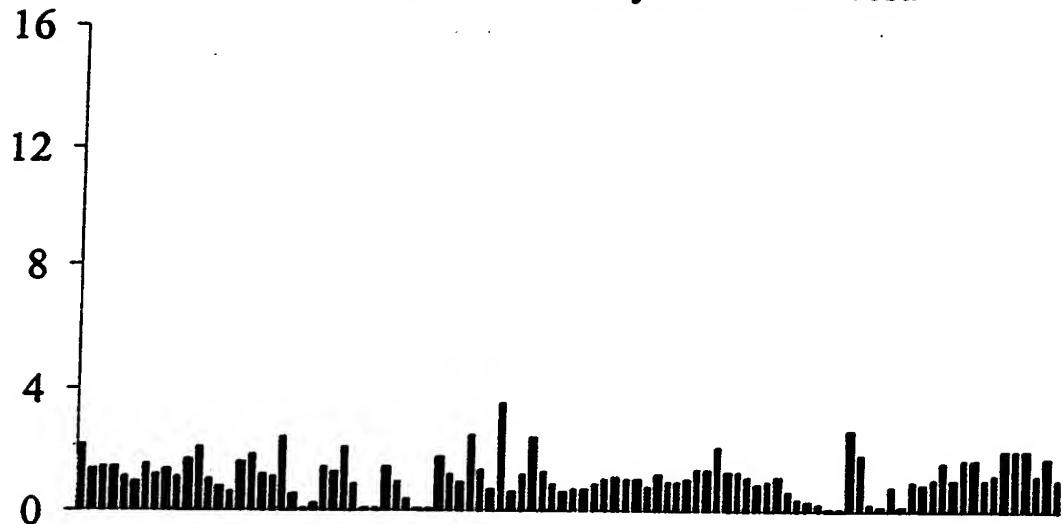

FIG. 19

NUCLEAR SIGNATURE
Cases with higher abnormality in rectal mucosa

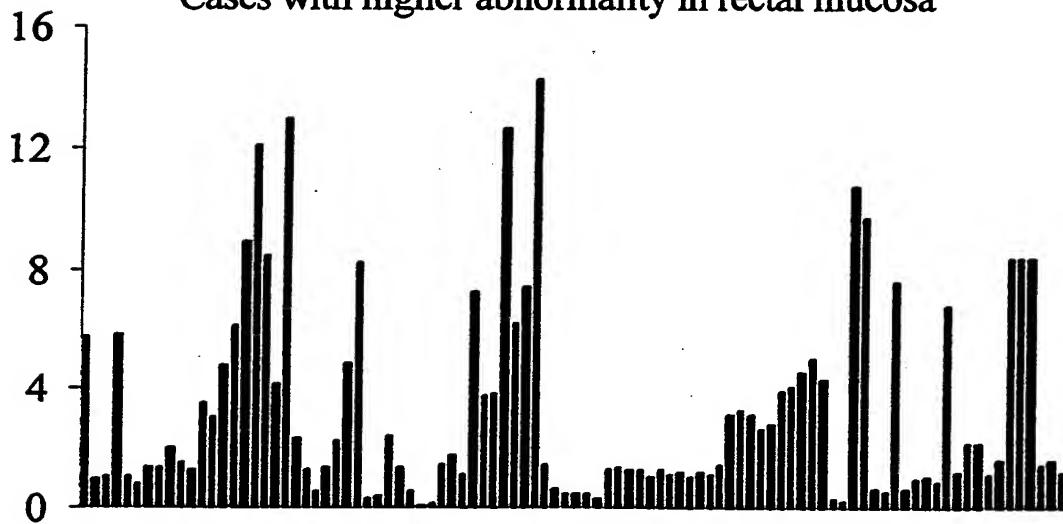

FIG. 20

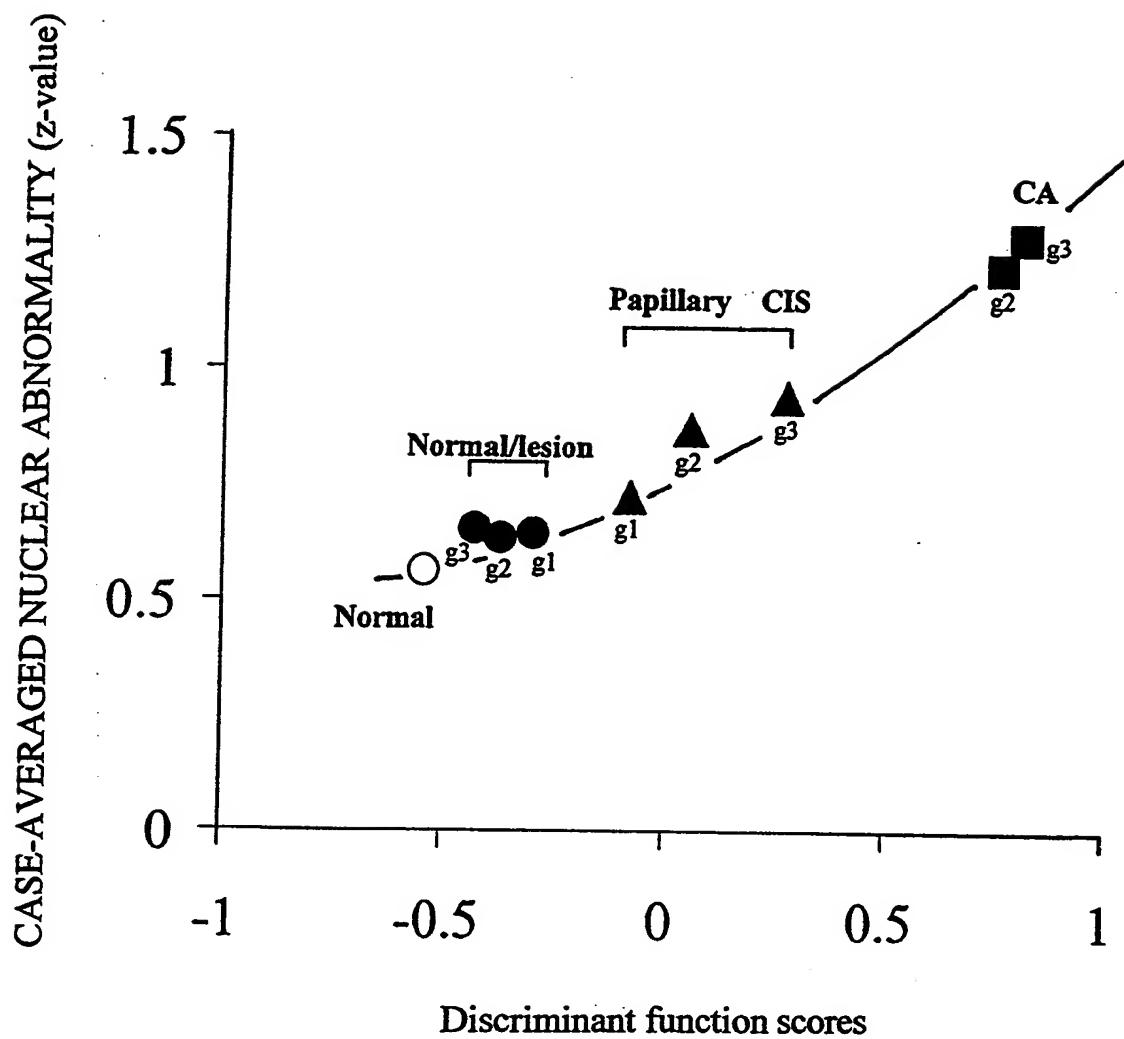

FIG. 21

FIG. 22

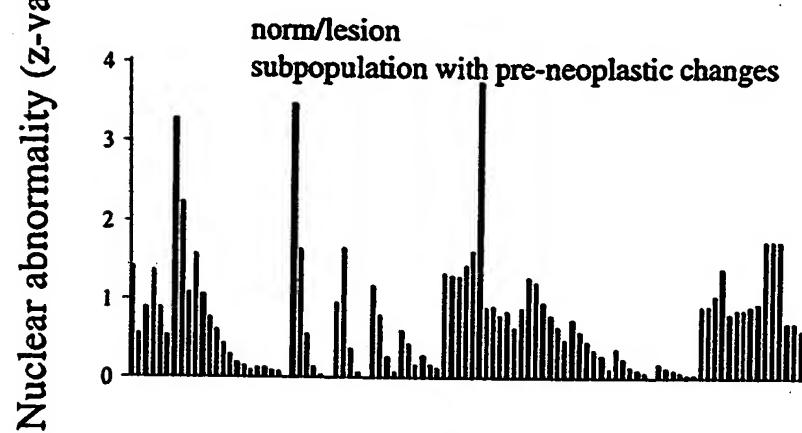

FIG. 23

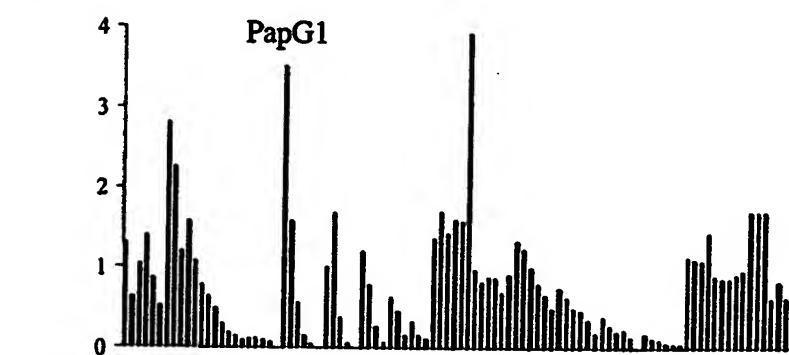

FIG. 24

93 karyometric features

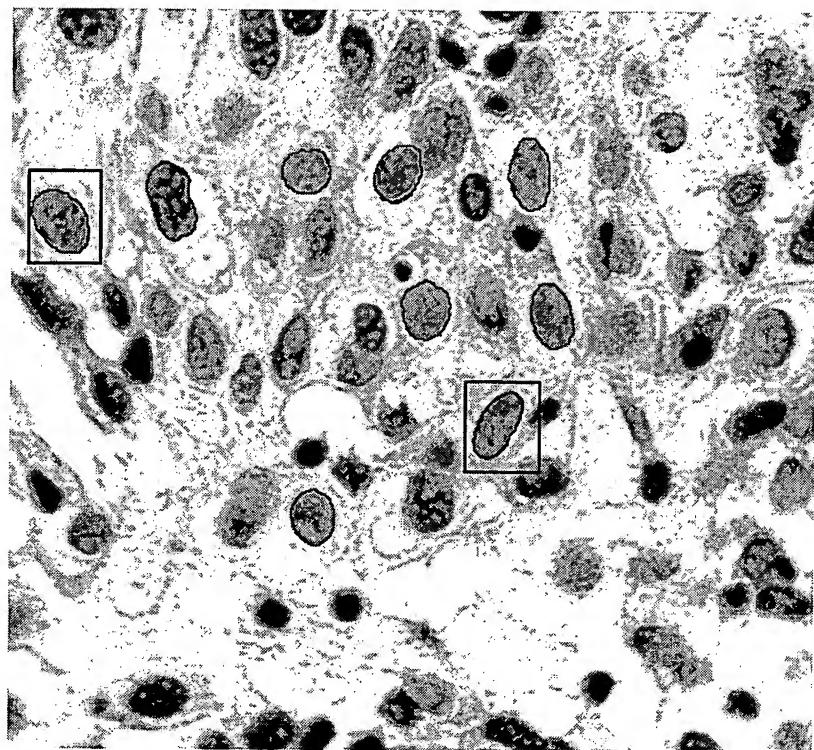

FIG. 25



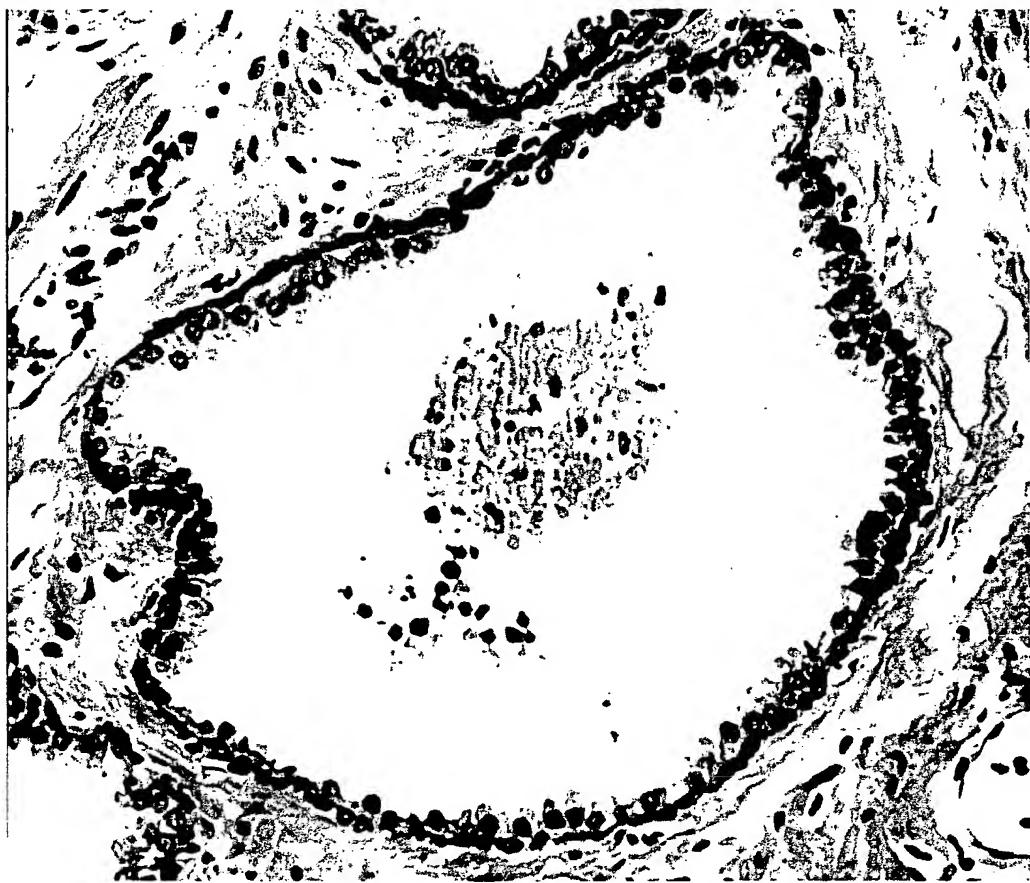

FIG. 26

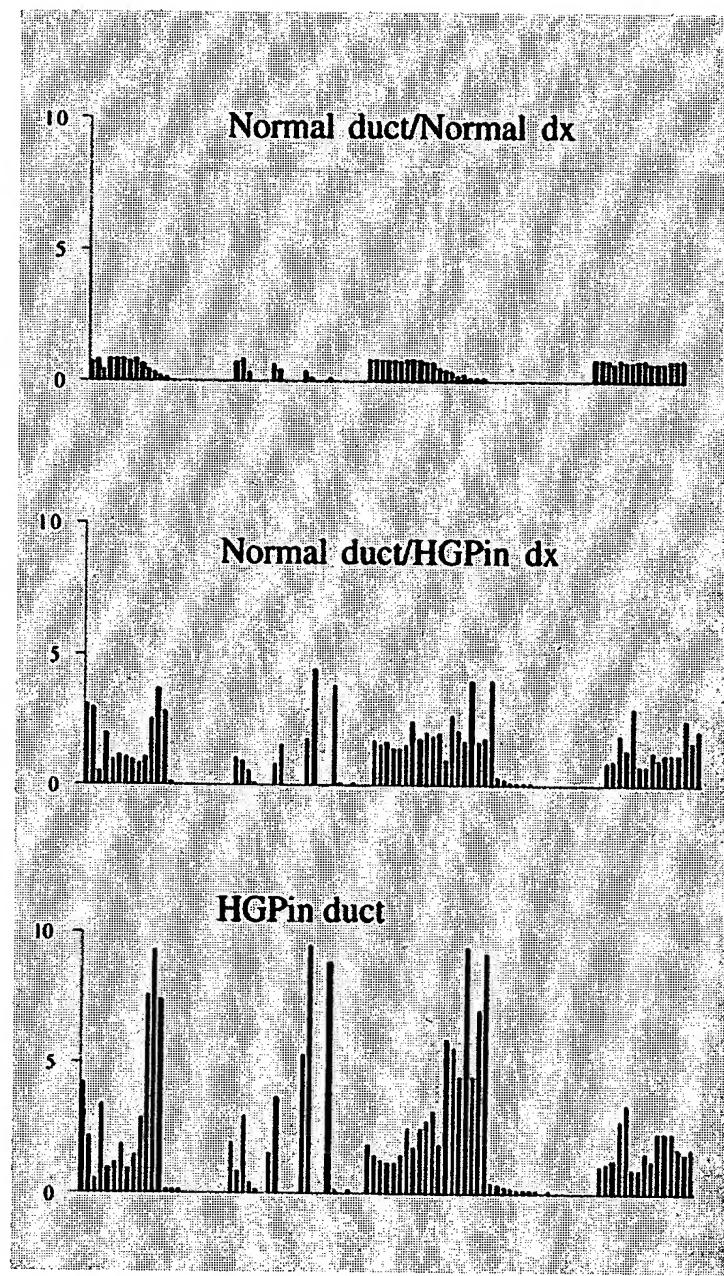

FIG. 27

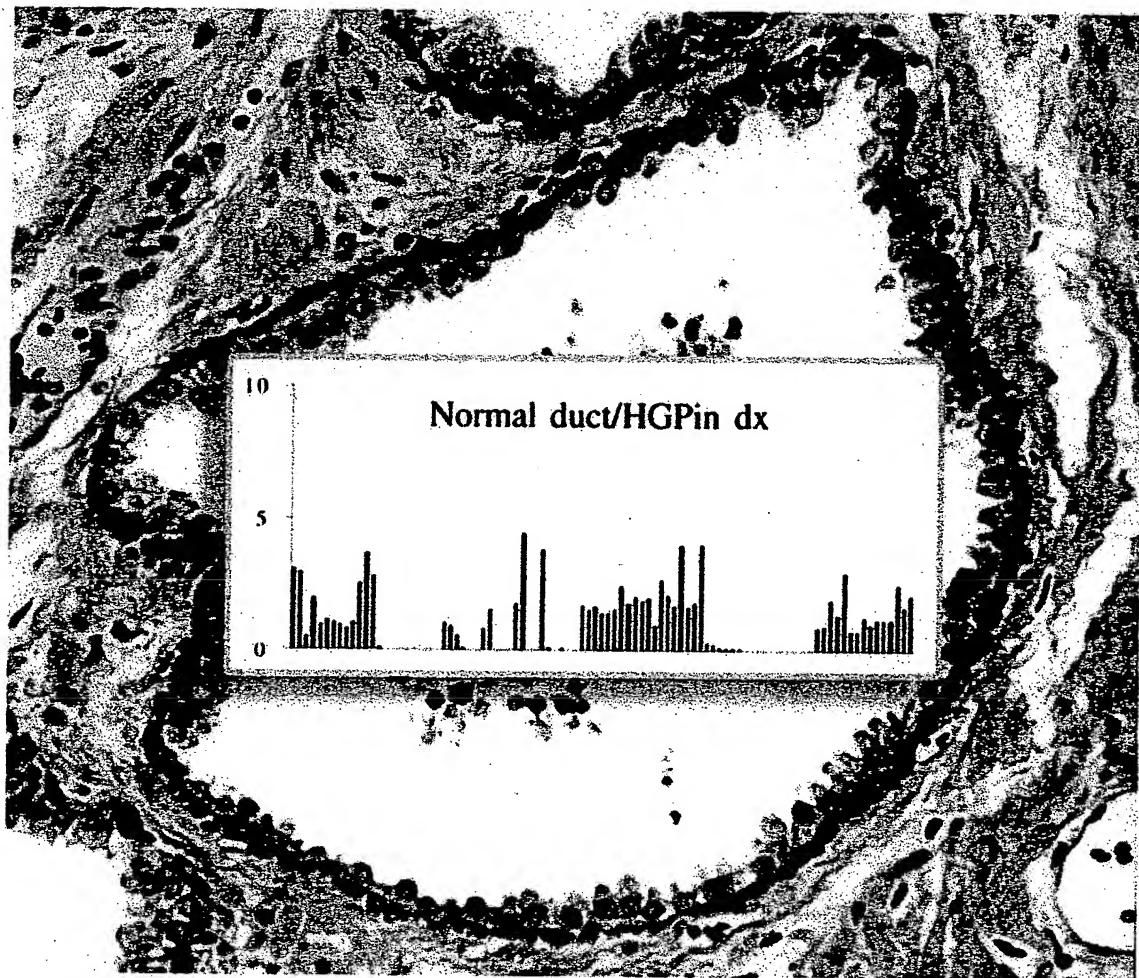

FIG. 28

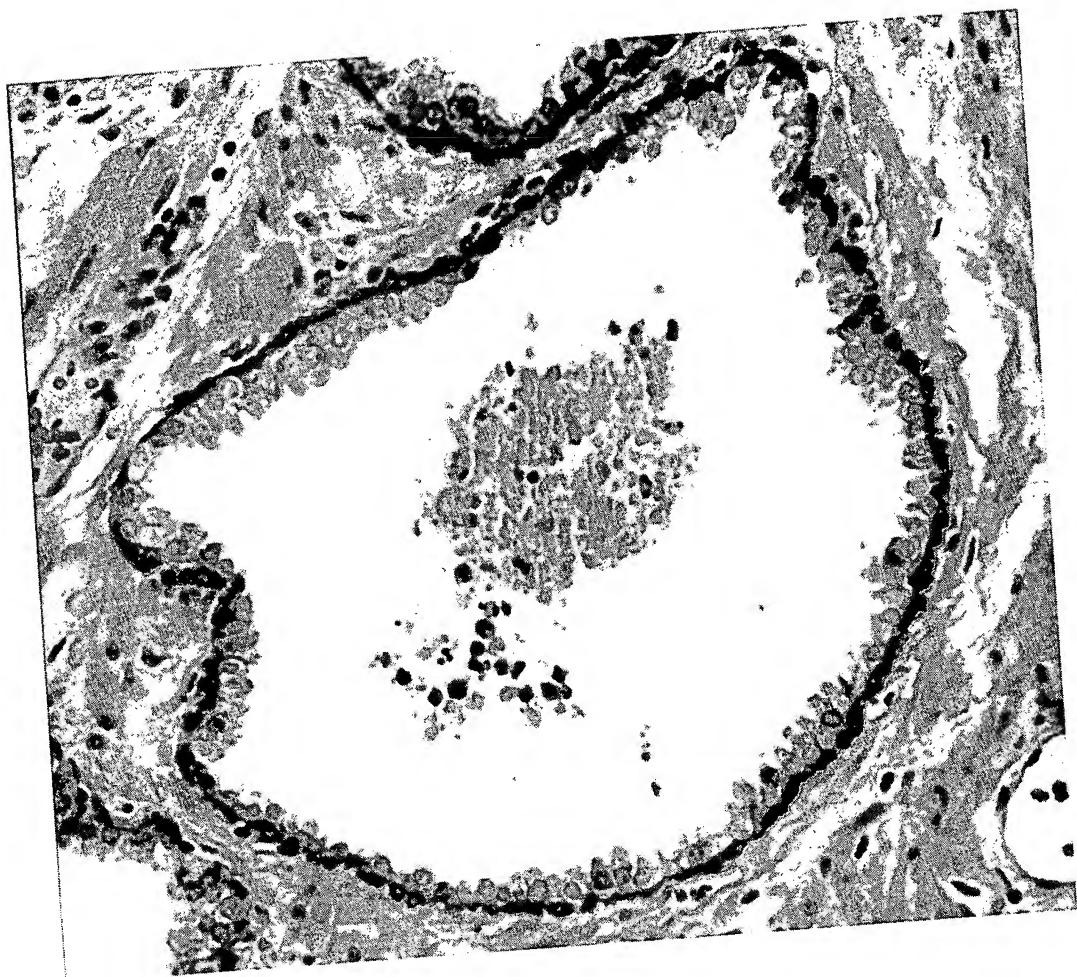

FIG. 29